Shoulder Injuries

Acromioclaviuclar injuries

Osteolysis of the distal clavicle

Clavicle fractures

Bankart Lesions
Hill-Sachs Lesion
Anterior Dislocation
Posterior Dislocation
Osteoarthritis
Multidirectional Instability
Adhesive Capsulitis
Referred Pain

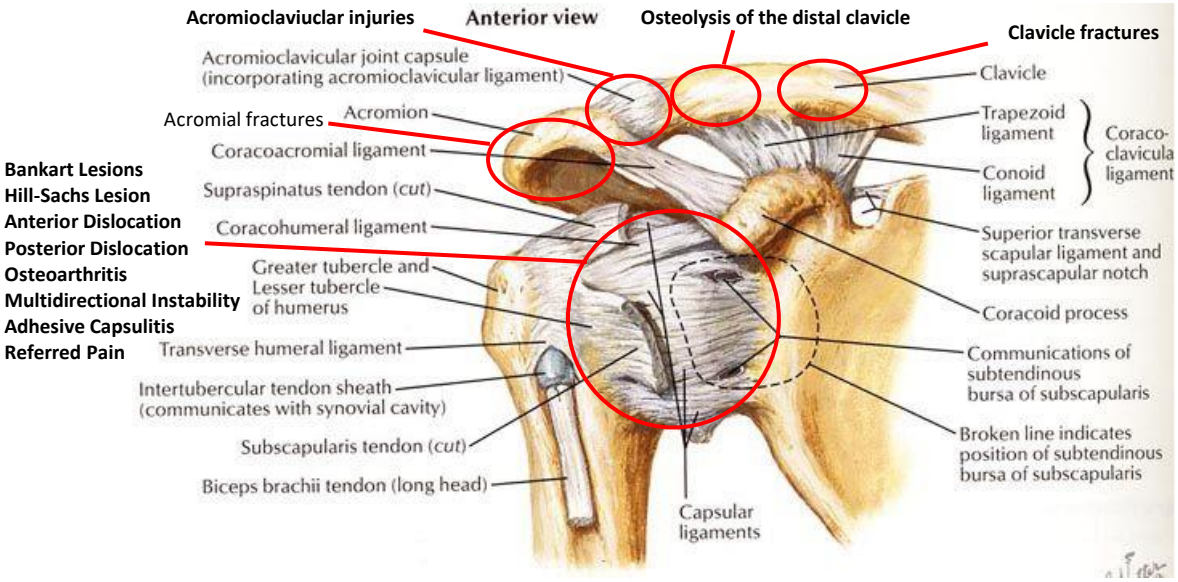

Image retrieved from: https://brentbrookbush.com/articles/anatomy-articles/joint-anatomy/shoulder-glenohumeral-joint/

Biceps tenosynovitis
Biceps rupture/tear

Pectoralis tear

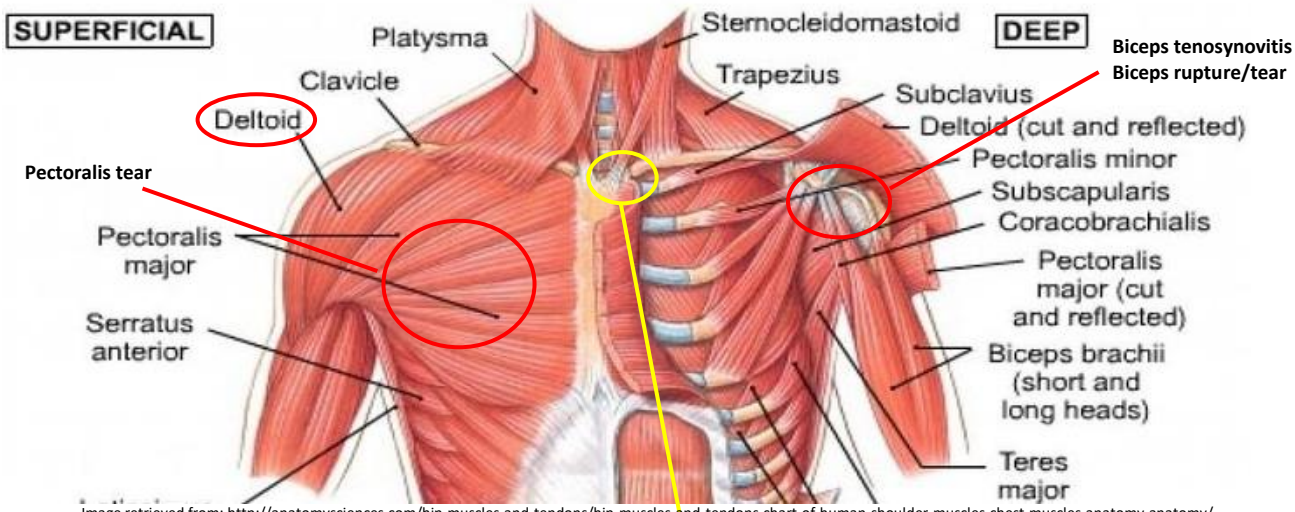

Image retrieved from: http://anatomysciences.com/hip-muscles-and-tendons/hip-muscles-and-tendons-chart-of-human-shoulder-muscles-chest-muscles-anatomy-anatomy/

Sternoclavicular injuries

Subacromial impingement
Subacromial bursitis

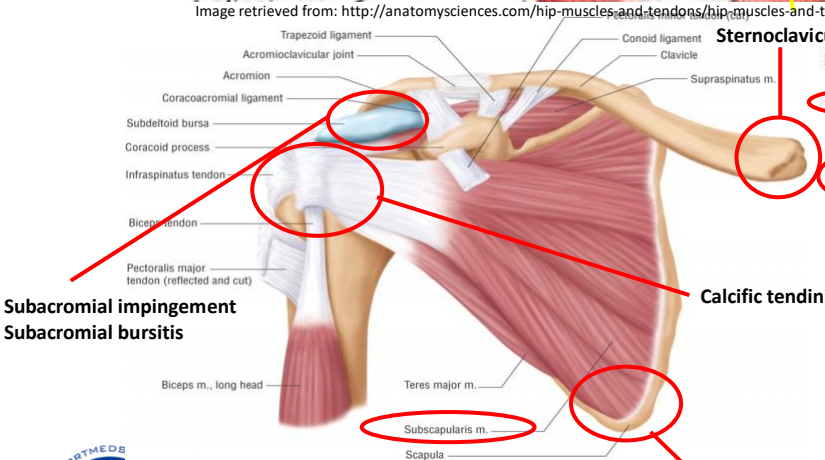

Image retrieved from: https://humananatomycharty.com/anatomy-of-the-shoulder-muscles/anatomy-of-the-shoulder-muscles-anatomy-of-the-shoulder-muscles-muscles-of-the-upper-arm-and/

Calcific tendinitis

Posterior muscles of the upper arm

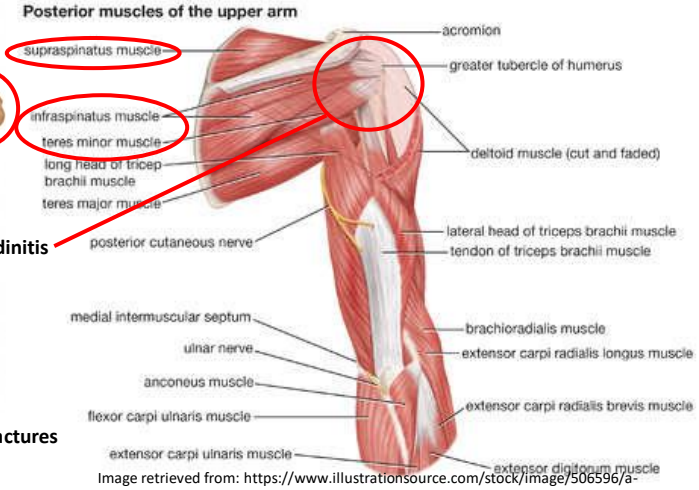

Image retrieved from: https://www.illustrationsource.com/stock/image/506596/a-posterior-view-of-the-muscles-of-the-human-upper-arm/?&results_per_page=1&detail=TRUE&page=2

Scapular fractures

Injury: Tendon/Muscle	# of cases seen	Age/Gender	Sport Type	Comments
Supraspinatus				
Infraspinatus				
Teres Minor				
Subscapularis				
Deltoid				
Biceps tenosynovitis				
Biceps rupture/tear				
Pectoralis tear				
Bone/Ligaments				
Acromioclavicular injuries				
Clavicle fractures				
Scapular fractures				
Acrominal fractures				
Bankart lesions				
Hill-Sachs lesions				
Anterior dislocation				
Posterior dislocation				
Sternoclavicular injuries				
Osteoarthritis				
Other				
Multidirectional instability				
Calcific Tendinitis				

Adhesive Capsulitis				
Osteolysis of distal clavicle				
Subacromial Impingement				
Subacromial bursitis				
Referred Pain				